

Pulmonary Hypertension Associated with ILD: Diagnosis and Management

Tyler Peck, MD

Pulmonary Vascular Disease Program
BIDMC Pulmonary, Critical Care, and Sleep Medicine

Beth Israel Lahey Health 

Beth Israel Deaconess
Medical Center



HARVARD MEDICAL SCHOOL
TEACHING HOSPITAL

Conflicts of Interest

Shareholder:

- Merck

Objectives

- Summarize the impact of pulmonary hypertension on patients with interstitial lung disease
- Highlight important mechanisms of disease in PH-ILD
- Discuss a diagnostic algorithm for PH-ILD, including screening and confirmatory testing
- Understand management options for PH in the ILD patient, including recent therapeutic advances (e.g. – inhaled treprostinil)

Understanding the Impact of PH in ILD

Prevalence

- Estimates vary widely = 3% - 90% depending on population chosen and timing of PH diagnosis
- Generalized cohorts estimate prevalence ~ 30%

Clinical Features:

- Exertional dyspnea
- Fatigue
- Lower extremity edema / volume overload



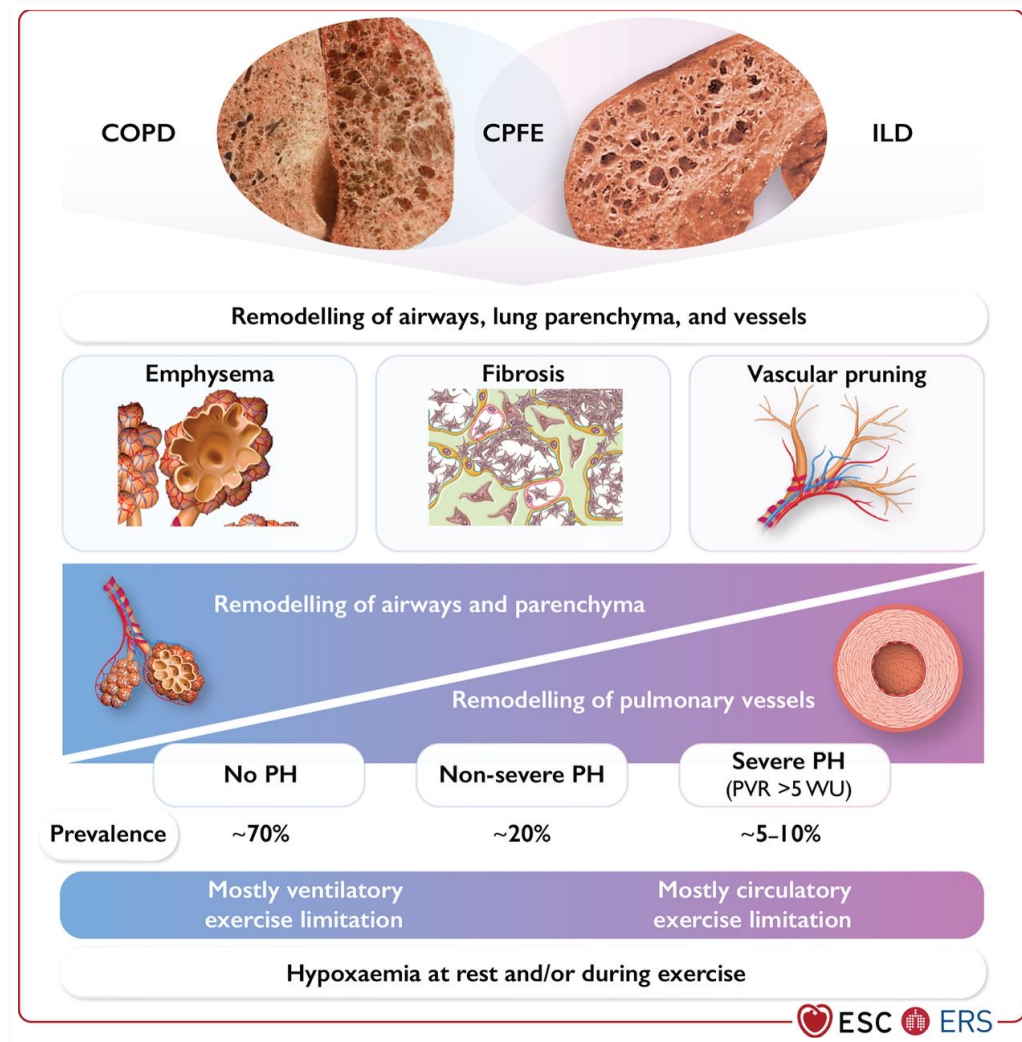

Understanding the Impact of PH in ILD

Contributing Factors

Local vascular compression/perivascular fibrosis

Vascular destruction/pruning

Chronic *irreversible* hypoxic vasoconstriction

Vascular inflammation

Biochemical pathways implicated include nitric oxide, prostacyclin, thromboxane, C-reactive protein, tumor necrosis factor alpha, transforming growth factor-beta, and vascular endothelial growth factor

Pathologic Findings

Vascular remodeling including:

- Intimal thickening
- Medial hypertrophy
- Distal muscularization of arterioles



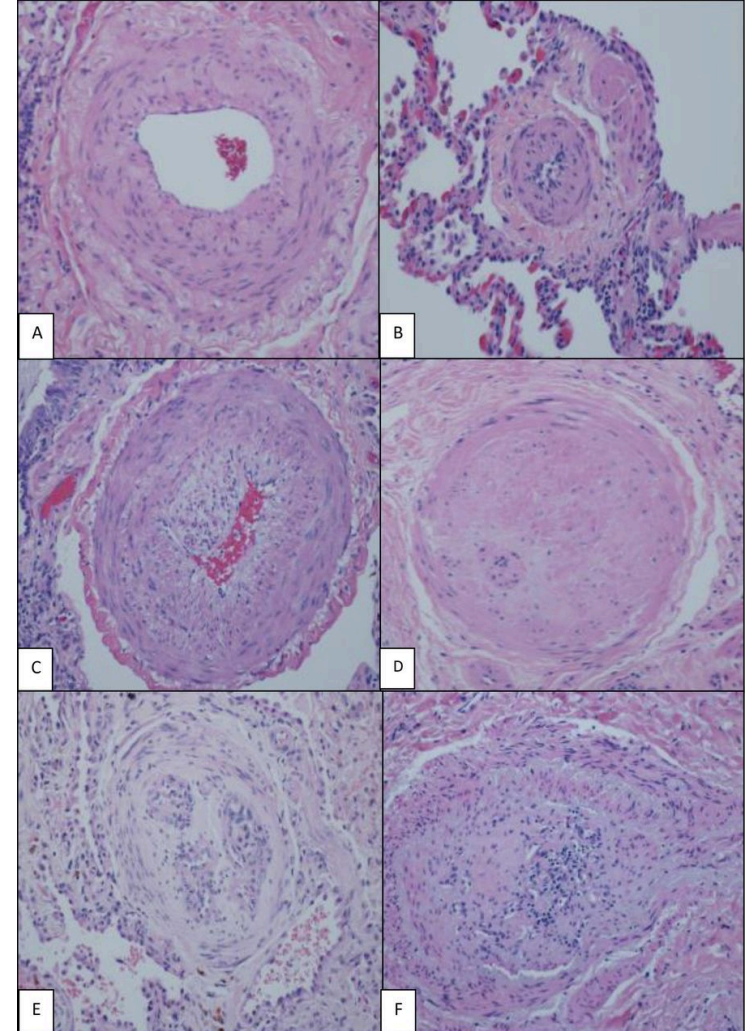

Dotan Y, Stewart J, Gangemi A, et al. *BMJ Open Respiratory Research* 2020;7:e000532.

Definition of PH-ILD and Severity

Recent updates in definition of PH

- mPAP > 20 mmHg
- Precapillary PH also with PVR \geq 3 Woods units (and now with increasing evidence and push to decrease to PVR cutoff of 2 WU)

Definition of PH-ILD and Severity

Recent updates in definition of PH

- mPAP > 20 mmHg
- precapillary PH also with PVR ≥ 3 Woods units (and now with increasing evidence and push to decrease to PVR cutoff of 2 WU)

Severe PH in Chronic Lung Disease

- Traditionally mPAP ≥ 35 mmHg (or ≥ 25 mmHg + cardiac index < 2.0 L/s/m²)
- However, data suggestive of worse survival in PVR > 5 WU in the ILD population



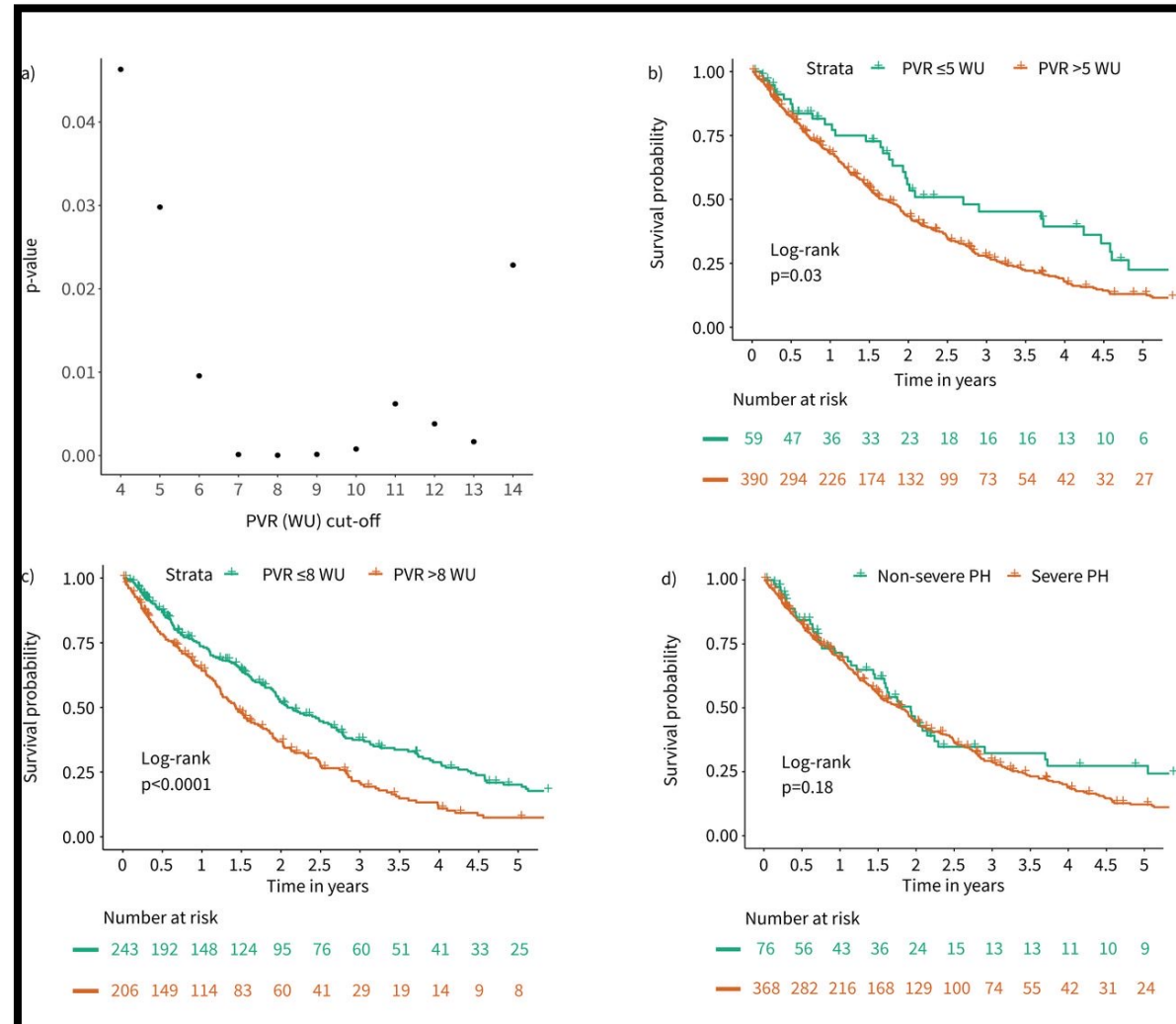

Olsson KM, Hoeper MM, Pausch C, et al. *Eur Respir J.* 2021;58(2):2101483

Non-Invasive Diagnostics

Transthoracic Echocardiography

- Traditionally moderate PH defined by estimated PASP ≥ 40 mmHg
- However, underestimation or overestimation of PASP by at least 10mmHg in around 50% of cases
- ePASP not obtained in many studies due to lack of adequate TR jet
- Move toward multimodal echo risk determination:
 - 1) RV pressure domain
 - 2) RV morphology domain
 - 3) RV functional domain

CT Imaging

- PA enlargement
- RV outflow hypertrophy
- Increased RV:LV ratio

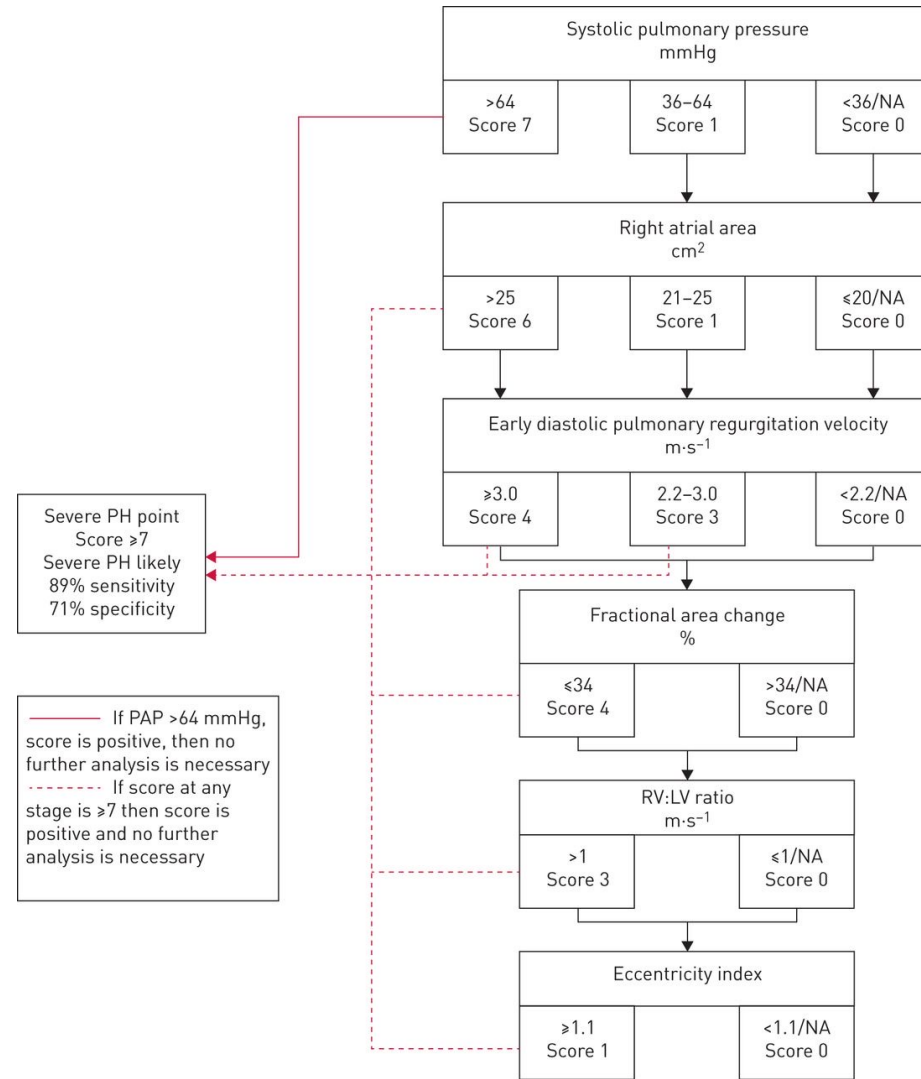

Right Heart Catheterization

Remains the gold standard for confirmatory testing in pulmonary hypertension, including PH-ILD

Indications:

- Needed for surgical planning (lung transplant, volume reduction surgery)
- Suspected severe PH-ILD and will aid in management in decisions
- Concern for alternate PH process

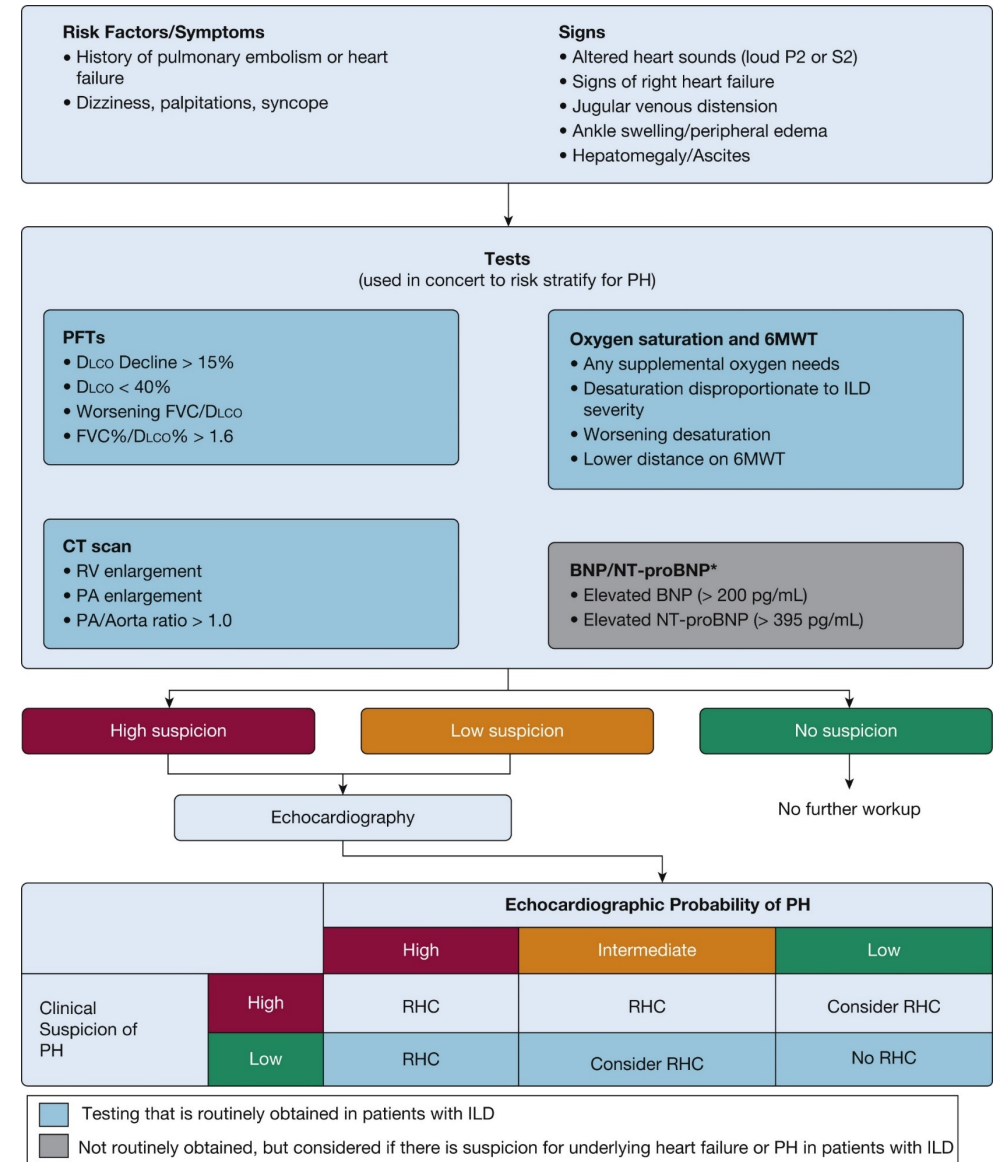

Basics of Management

Treatment Concepts:

- Treatment of underlying lung disease
- Address chronic hypoxemia or hypercarbia with respiratory support (supplemental oxygen or NIPPV)
- Preventative care – immunizations, PJP prophylaxis

PAH Treatment



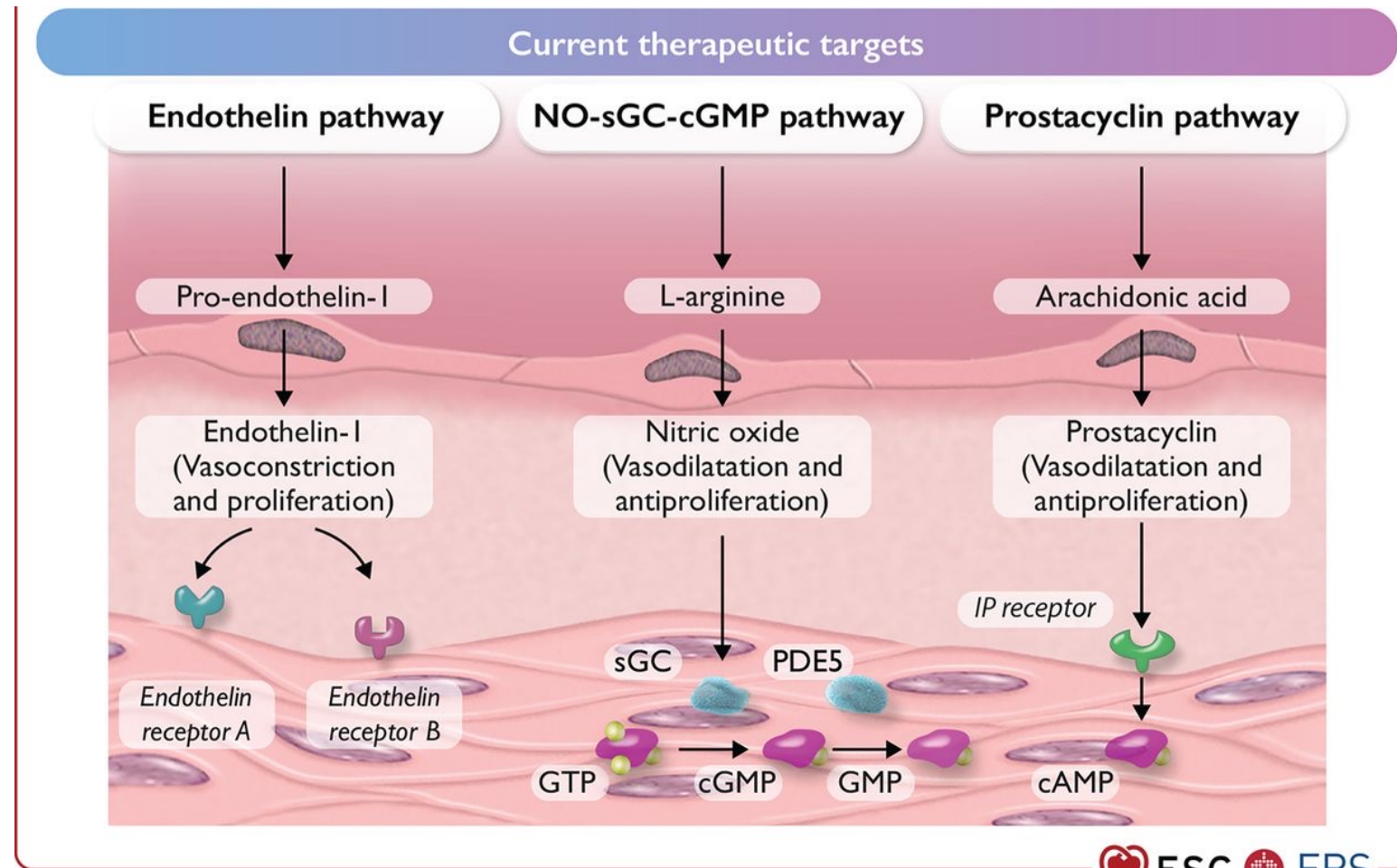

PAH Therapy is Not Generalizable to PH-ILD

Trials studying oral pulmonary vasodilator therapy in PH-ILD have consistently not reached their primary end-point, some demonstrating unacceptable risk profiles

- Ambrisentan
 - ARTEMIS-IPF = terminated early for lack of benefit; treatment group more likely to have disease progression and respiratory hospitalizations
- Riociguat
 - RISE-IIP = terminated early for increased serious adverse events in treatment group; lack of signal for benefit, increased serious adverse events, and increased incidence of death
- Sildenafil
 - STEP-IPF = did not demonstrate improvement in 6MWD in advanced IPF; however, possible benefit (post-hoc subgroup analysis) in patients with RV dysfunction

INCREASE Trial

Phase 3 RCT evaluating inhaled treprostinil vs placebo in PH-ILD

- Enrolled 326 patients

Cause of lung disease — no. (%)			
Idiopathic interstitial pneumonia	65 (39.9)	81 (49.7)	146 (44.8)
Chronic hypersensitivity pneumonitis	10 (6.1)	9 (5.5)	19 (5.8)
Occupational lung disease	5 (3.1)	1 (0.6)	6 (1.8)
Combined pulmonary fibrosis and emphysema	42 (25.8)	40 (24.5)	82 (25.2)
Connective tissue disease	40 (24.5)	32 (19.6)	72 (22.1)
Other	1 (0.6)	0	1 (0.3)
Idiopathic interstitial pneumonia subcategory — no. (%)			
Idiopathic pulmonary fibrosis	37 (22.7)	55 (33.7)	92 (28.2)
Idiopathic nonspecific interstitial pneumonia	21 (12.9)	16 (9.8)	37 (11.3)
Respiratory bronchiolitis associated with interstitial lung disease	2 (1.2)	0	2 (0.6)
Desquamative interstitial pneumonia	0	1 (0.6)	1 (0.3)
Acute interstitial pneumonia	0	1 (0.6)	1 (0.3)
Unclassified idiopathic interstitial pneumonia	5 (3.1)	8 (4.9)	13 (4.0)

INCREASE Trial

Phase 3 RCT evaluating inhaled treprostinil vs placebo in PH-ILD

- Met primary end-point of change in peak 6MWD at 16 weeks
- Adverse effects included headache, cough, dyspnea, dizziness, nausea, fatigue, diarrhea, and throat irritation; no serious adverse events reported more frequently in treatment group vs placebo

Table 2. Summary of Primary and Secondary End Points.*

End Point	Inhaled Treprostinil (N=163)	Placebo (N=163)	Treatment Effect (95% CI)	P Value
Primary end point				
Change in peak 6-minute walk distance from baseline to wk 16 — m†	21.08±5.12	-10.04±5.12	31.12±7.25 (16.85 to 45.39)‡	<0.001
Secondary end points§				
Change in plasma concentration of NT-proBNP from baseline to wk 16¶				
Mean (±SD) change — pg/ml	-396.35±1904.90	1453.95±7296.20		
Median — pg/ml	-22.65	20.65		
Range — pg/ml	-11,433.0 to 5373.1	-5483.3 to 87,148.3		
Ratio to baseline	0.85±0.06	1.46±0.11	0.58±0.06 (0.47 to 0.72)‖	<0.001
Occurrence of clinical worsening — no. (%)				
Any event	37 (22.7)	54 (33.1)	0.61 (0.4 to 0.92)**	0.04
Hospitalization for cardiopulmonary indication	18 (11.0)	24 (14.7)		
Decrease in 6-minute walk distance of >15% from baseline	13 (8.0)	26 (16.0)		
Death from any cause	4 (2.5)	4 (2.5)		
Lung transplantation	2 (1.2)	0		
Least-squares mean change in peak 6-minute walk distance from baseline to wk 12 — m†	18.77±4.99	-12.52±5.01	31.29±7.07 (17.37 to 45.21)‡	<0.001
Least-squares mean change in trough 6-minute walk distance from baseline to wk 15 — m	9.3±5.5	-12.7±5.5	21.99±7.7 (6.85 to 37.14)‡	0.005††



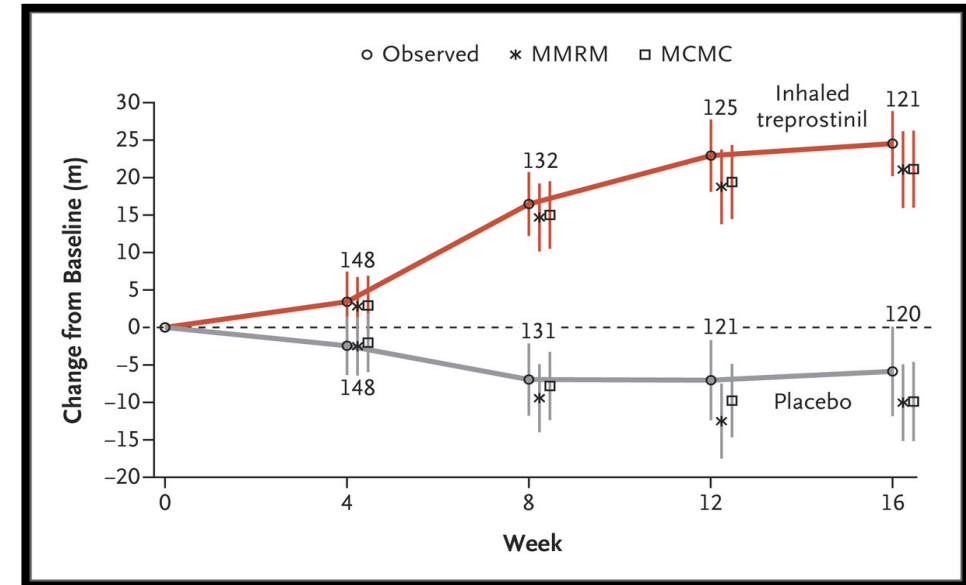

Waxman A, Restrepo-Jaramillo R, Thenappan T, et al. *N Engl J Med.* 2021;384(4):325-334

INCREASE Trial

Phase 3 RCT evaluating inhaled treprostinil vs placebo in PH-ILD

- Also noted that there was a significant increase in FVC (% predicted) in the treatment group vs placebo group
- Post-hoc subgroup analysis suggests greatest improvement in patients with idiopathic interstitial pneumonia, particularly those with idiopathic pulmonary fibrosis

Now → TETON is enrolling

- Phase 3 RCT comparing change in absolute FVC at 52 weeks in patients with IPF on inhaled treprostinil vs placebo

Lung Transplant in PH-ILD

No significant impact on long-term outcomes, though short-term metrics impacted – not an exclusion criteria

2015 analysis of UNOS registry data

- 2542 IPF patients undergoing lung transplant
- No increased risk of death in PH group

Other studies suggest:

- Increased ischemic time, increased incidence of primary graft dysfunction



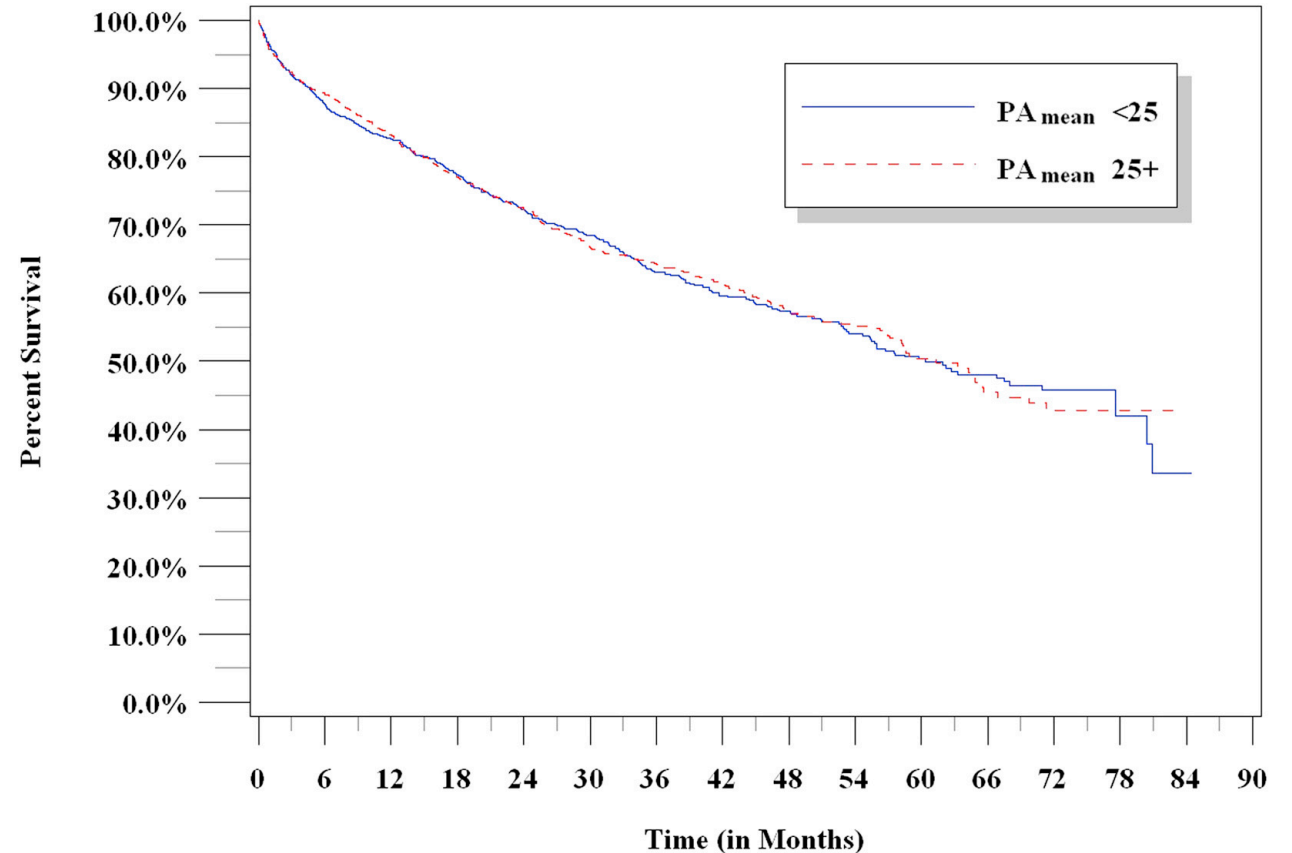

Summary

- PH-ILD affects approximately 30% of patients with ILD and shares some pathophysiologic mechanisms with PAH
- Diagnosis of PH-ILD involves screening by echocardiography and confirmation by right heart catheterization
- Pharmacologic treatment options for PH-ILD have been limited given many negative therapeutic trials, though now recent data shows benefit with inhaled treprostinil (at least on short term outcomes)
- PH-ILD is not in and of itself a contraindication to lung transplant